Desmoplastic Malignant Melanoma

Amelano-
tic

Patchy
Chronic
Inflam-
matory
cells



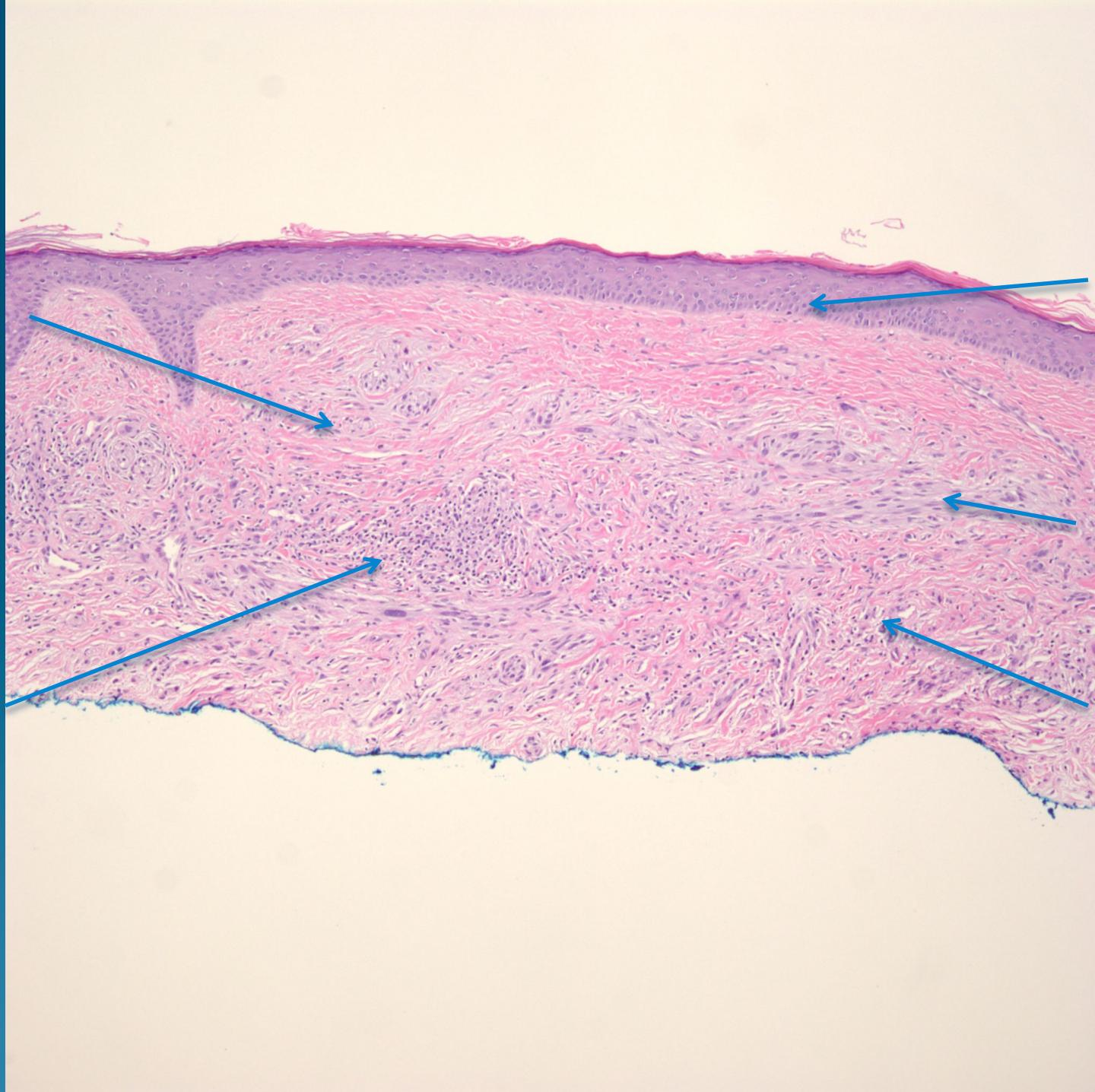

Minimal
To absent
Junctional
Compo-
nent

Myxoid
Back-
ground

Spindle cel
With
minimal
Pleomor-
phism